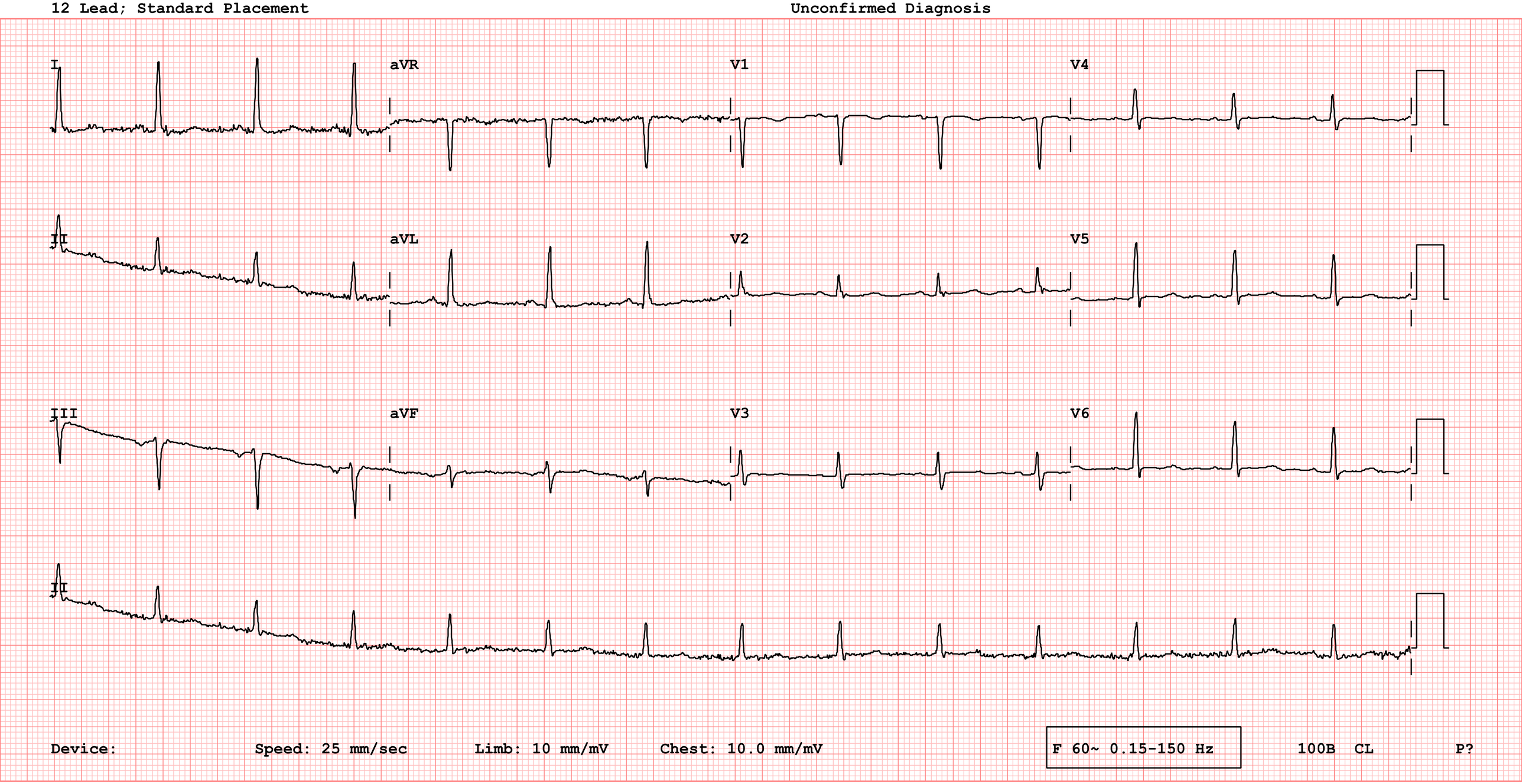
VEMUNURI HEMALATHA 30/09/2021 17:17:22

61 Years Female SRINIVASA HEART CENTRE,HNK,WGL.

Rate	84	. SINUS OR ECTOPIC ATRIAL RHYTHM	P axis (-45,135)
RR	714	. ABNORMAL R-WAVE PROGRESSION, EARLY TRANSITION	QRS area>0 in V2
PR	148	. LVH BY VOLTAGE	R >1.10 in aVL
QRSD	84	. BORDERLINE T ABNORMALITIES, DIFFUSE LEADS	T flat/neg
QT	506	. PROLONGED QT INTERVAL	QTc >500mS
QTcB	599	. BASELINE WANDER IN LEAD(S) II,III,aVR,aVL,aVF	
QTcF	566		
--AXIS--			
P	-45		
QRS	-5		
T	19		

- ABNORMAL ECG -

12 Lead; Standard Placement Unconfirmed Diagnosis



Device: Speed: 25 mm/sec Limb: 10 mm/mV Chest: 10.0 mm/mV F 60~ 0.15-150 Hz 100B CL P?